

Cover image: (A) Skin hyperextensibility at the elbow.19 For the neck, elbow and knees, the stretched measurement should be at least 3 cm to be considered hyperextensible. (B) Widened, atrophic scarring on forehead.¹⁷ (G) Knee extension beyond 10∘ in a boy with kyphoscoliotic EDS.17 (see van Dijk FS, et al. page 92).

Highlights from this issue

Editors' commentary PEM Smith, GN Fuller

Reviews

90 **Ehlers-Danlos syndromes:** importance of defining the type F S van Dijk, N Ghali, A Chandratheva

Spontaneous intracranial hypotension S Cheema, D Mehta, A Qureshi, P Sayal,

S Kamourieh, I Davagnanam, M Matharu

How to do it

106 Drop attacks: a practical guide E Manford, A Garg, M Manford

Neurological rarities

114 Supraorbital neuralgia in leprosy S Sharma, P Sharma, U K Chandra, S Kande

116 Neurosarcoidosis with chronic cough and Horner's syndrome E Callanan, P Mcnamara, G Ingle

A difficult case

121 Strachan's syndrome and riboflavin deficiency C Kramarz, J McHugh, A Rossor

129 Refractory status epilepticus arrested by vagus nerve stimulation S Mehboob, S M Sureshkumar, L Fernandes, E Wright, M Ray, J Goodden, M Maguire

134 Chorea and polycythaemia vera C Gribbin, A Yasmin, P Gallagher

137 Tubular aggregate myopathy causing progressive fatiguable weakness Q Fan, K Gwathmey, X Du, A Seth, A Corse

141 Sarcoid optic neuropathy P Fraiman, A L Valente, M E S F Barreto, N L Silva, F M Rezende Filho, V L Braga, M P Moraes, J L Pedroso, O G P Barsottini

144 Erdheim-Chester disease: misdiagnosed as multiple sclerosis J Yang, L Imlay-Gillespie, J G Dierkes, T K Khoo

148 Dural arteriovenous fistula of the craniocervical junction C Koutsioumpa, D Ho, C Siegel, N Patel, S Smirnakis, V Babikian

Image of the moment

152 Neurosyphilis masquerading as autoimmune encephalitis D Teixeira Urzêdo Queiroz, I de Cássia Marques Leocádio, L H Poggianella Esteves Santana, C Sales Carlos, J V Lage Guerra, P Silva Ribeiro, E M Faleiros Cardoso Nunes, A de Alvarenga Mafra Batista, B da Silva Guimarães, F M Rezende Dias, G Chagas Lourenço, L Bruno Rezende

155 Calcified cerebral emboli: the salted pretzel sign B A Rodrigues, M Magriço, I Carmo e Pinto, P Vilela, J P Marto

157 Azygous anterior cerebral artery **6** infarction N Fernando, U Ranawaka

What to do when

160 Functional freezing of gait: lessons from compensation J Nonnekes, M Tibben, L van de Venis, B R Bloem

Neuromythology

163 Incongruence in FND: time for retirement J Stone

Neurological miscellany

166 I told you I was ill J Kelly, M M O'Donnell, S Wrigley, Á Merwick, S Lefter

Test yourself

169 Diffuse and acute pain syndrome in a 60-year-old woman T Baumgartner, M Théaudin, V Loser



This article has been chosen by the Editor to be of special interest or importance and is freely available online.

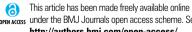

OPEN ACCESS under the BMJ Journals open access scheme. See http://authors.bmj.com/open-access/



This journal is a member of and subscribes to the principles of the Committee on Publication Ethics

www.publicationethics.org



Book club

173 Histories S Nasse

ABN News

174 ABN news L Kinton

Carphology

176 Carphology A F Ben

Electronic page

e1 Correction: Amantadine toxicity causing visual hallucinations