



OPEN ACCESS

# Phenotypical variation in Alzheimer's disease: insights from posterior cortical atrophy

C F Slattery, S J Crutch, J M Schott

Dementia Research Centre,  
Department of  
Neurodegenerative Disease, UCL  
Institute of Neurology, London,  
UK

**Correspondence to**

Dr J M Schott, Dementia  
Research Centre, Institute of  
Neurology, UCL, London  
WC1N 3BG, UK;  
j.schott@ucl.ac.uk

Accepted 18 August 2014

Neurology, perhaps more than any other field of medicine, relies on a close association between clinical phenotype and underlying pathology. This is certainly the case for the neurodegenerative diseases where despite advances in genetics and biomarkers a careful clinical assessment remains the key to accurate diagnosis. In this context, Alois Alzheimer's description of the association between progressive cognitive decline centred on episodic memory and the presence of amyloid plaque and tau tangle pathology remains central to our formulation of Alzheimer's disease—although his original case was highly atypical, being a young woman now known to have an autosomal dominantly inherited form of the disease.<sup>1</sup>

A fundamental question that underlies all neurodegenerative disorders is why certain pathologies associate fairly reliably with certain clinical phenotypes. Seminal pathology studies in Alzheimer's disease showed that amyloid plaque and tangle pathology spreads through the brain in a fairly predictable sequence, starting in the medial temporal lobe before involving other neocortical structures;<sup>2</sup> this sequential spread—particularly of tau pathology—correlates broadly with the typical progression of symptoms. More recently, the availability of biomarkers has allowed for other aspects of the pathological cascade to be assessed in vivo. Cerebrospinal fluid allows for measurement of brain-enriched proteins, inflammation and synaptic dysfunction; positron-emission tomography allows for visualisation of abnormal deposits of amyloid and tau, and patterns of glucose metabolism; and MRI techniques allow for quantification of neuronal cell loss (atrophy), and for interrogation of structural and functional connectivity, perfusion and tissue microstructure. Together,

these techniques are opening up ever earlier and more accurate diagnosis,<sup>3</sup> as well as providing insights into the interaction between different pathological processes. Thus, the pathology of Alzheimer's disease is emerging as a much more dynamic process than previously thought, likely to include accumulation of—and interaction between—several different protein moieties, inflammation, self-promoting propagation of pathology through a vulnerable 'default mode' network, perhaps via prion-like spread, synaptic breakdown, neurochemical loss and neuronal cell death, all of which occur well before the emergence of symptoms.

While amyloid plaques and neurofibrillary tangles are most commonly associated with an amnesic syndrome, individual patients inevitably have different constellations and degrees of cognitive symptomatology, with some having sufficiently unusual phenotypes to be considered as having distinct disease variants.<sup>4</sup> These include patients with prominent dysexecutive or behavioural problems (frontal Alzheimer's disease), those presenting with word-finding difficulties and pauses in speech (logopenic aphasia), with perhaps the most striking clinical phenotype being those with various combinations of cortical visual dysfunction, apraxia and dyscalculia with relative sparing of episodic memory (posterior cortical atrophy). Beh *et al*<sup>5</sup> provide a valuable clinical overview of the posterior cortical atrophy syndrome, with a particular focus on the often very striking and distinctive visual phenomenology these patients experience.

How can the same broad underlying pathology be associated with such markedly different clinical manifestations? Aside from having very different initial symptoms, there are several other notable



► <http://dx.doi.org/10.1136/practneurol-2014-000883>

**To cite:** Slattery CF, Crutch SJ, Schott JM. *Pract Neurol* Published Online First: [please include Day Month Year] doi:10.1136/practneurol-2014-000955



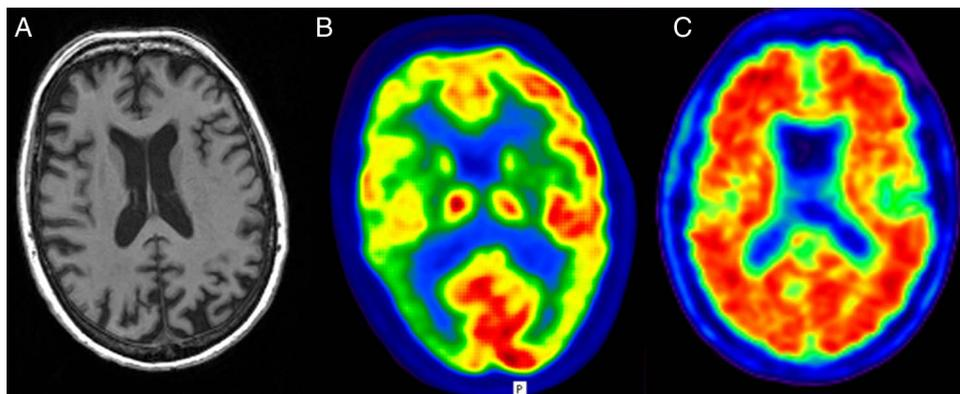

**Figure 1** Structural, functional and molecular imaging in posterior cortical atrophy due to Alzheimer's disease. Volumetric T1 MR brain imaging (A) shows prominent posterior volume loss, 18F-fluorodeoxyglucose positron-emission tomography (PET) scanning (B) shows cortical hypometabolism (cool colours) most prominent in both parietal lobes, while 18F-florbetapir PET (C) shows widespread cortical amyloid deposition suggesting that phenotypic diversity in Alzheimer's disease cannot all be explained by regional amyloid deposition. (Note: For clinical purposes, 18F-florbetapir images should be interpreted on a grey rather than colour scale).

differences between the posterior cortical atrophy and amnesic forms of Alzheimer's disease.<sup>6</sup> Patients with posterior cortical atrophy are usually (although not exclusively) younger, typically with disease onset in the 50s or 60s. While pathological studies show that the extent and topography of amyloid deposition it is not absolutely identical in amnesic and posterior cortical atrophy-Alzheimer's disease, amyloid burden as measured using positron-emission tomography shows global cortical deposition in both variants, in marked contrast to the posterior neuronal loss and hypometabolism typical of posterior cortical atrophy (figure 1). There is also evidence for important similarities and key differences in the pattern of network breakdown in the different Alzheimer's disease variants.<sup>7</sup> Finally, there may be genetic differences between posterior cortical atrophy and amnesic Alzheimer's disease, with hints that despite their typically young age of onset, patients with posterior cortical atrophy may be less likely than expected to carry the most common genetic risk for sporadic Alzheimer's disease, an ApoE E4 allele.<sup>8</sup>

Identifying common and discordant genetic (and environmental) risk factors for posterior cortical atrophy and typical Alzheimer's disease, combined with neuroimaging, cerebrospinal fluid and other biomarkers, may provide fundamental insights into Alzheimer's disease pathogenesis. It is entirely plausible that different risk factors influence the rate, timing and site of amyloid deposition; whether or when amyloid deposition leads to neurodegeneration; and which neuronal networks bear the brunt of the disease, in turn influencing how pathology spreads through the brain, and what symptoms predominate. Scientific interest aside, neurologists should be alert to the fact that Alzheimer's disease can present with unusual phenotypes, and that these are important to recognise to allow prompt diagnosis and appropriate

treatment, support and guidance (eg, for posterior cortical atrophy, see <http://www.ucl.ac.uk/drc/pcasupport>). It is equally important not to overlook the existence or emergence of impairments in visual and other non-memory functions even in patients presenting with amnesic Alzheimer's disease, noting that such deficits were found even in Alois Alzheimer's index case, whom he noted: '...holds the book in such a way that one has the impression that she has a loss in the right visual field'.<sup>9</sup>

**Acknowledgements** This work was supported by the NIHR Queen Square Dementia Biomedical Research Unit. The Dementia Research Centre is supported by Alzheimer's Research UK, Brain Research Trust and The Wolfson Foundation. The images in the figure were acquired as part of a study funded by AVID Radiopharmaceuticals (a wholly owned subsidiary of Eli Lilly) and the UK FTD support group.

**Contributors** JMS wrote the initial draft and CFS and SJC redrafted it. All authors agreed on the submitted version.

**Competing interests** None.

**Ethics approval** NRES Committee London—Central.

**Provenance and peer review** Commissioned. Internally peer reviewed

**Open Access** This is an Open Access article distributed in accordance with the Creative Commons Attribution Non Commercial (CC BY-NC 4.0) license, which permits others to distribute, remix, adapt, build upon this work non-commercially, and license their derivative works on different terms, provided the original work is properly cited and the use is non-commercial. See: <http://creativecommons.org/licenses/by-nc/4.0/>

## REFERENCES

- 1 Muller U, Winter P, Graeber MB. A presenilin 1 mutation in the first case of Alzheimer's disease. *Lancet Neurol* 2013;12:129–30.
- 2 Braak H, Braak E. Neuropathological staging of Alzheimer-related changes. *Acta Neuropathol* 1991;82:239–59.
- 3 Dubois B, Feldman HH, Jacova C, *et al*. Advancing research diagnostic criteria for Alzheimer's disease: the IWG-2 criteria. *Lancet Neurol* 2014;13:614–29.

- 4 Warren JD, Fletcher PD, Golden HL. The paradox of syndromic diversity in Alzheimer disease. *Nature reviews. Neurology* 2012;8:451–64.
- 5 Beh SC, Calabresi P, *et al.* Hiding in plain sight: a closer look at posterior cortical atrophy. *Pract Neurol* Published Online First: 12 Sep 2014 doi:10.1136/practneurol-2014-000883
- 6 Crutch SJ, Lehmann M, Schott JM, *et al.* Posterior cortical atrophy. *Lancet Neurol* 2012;11:170–8.
- 7 Lehmann M, Ghosh PM, Madison C, *et al.* Diverging patterns of amyloid deposition and hypometabolism in clinical variants of probable Alzheimer's disease. *Brain* 2013;136 (Pt 3):844–58.
- 8 Schott JM, Ridha BH, Crutch SJ, *et al.* Apolipoprotein e genotype modifies the phenotype of Alzheimer disease. *Arch Neurol* 2006;63:155–6.
- 9 Maurer K, Volk S, Gerbaldo H. Auguste D and Alzheimer's disease. *Lancet* 1997;349:1546–9.