



Credit: PAUL PARKER/SCIENCE PHOTO LIBRARY

Papilloedema of the eye, ophthalmoscope image. Papilloedema is the congestion and swelling of the optic disc (upper right), the red circular region where the optic nerve enters the retina. The condition has resulted in haemorrhaging (dark areas of bleeding) from the retinal blood vessels around the optic disc. Papilloedema results from increased pressure within the skull, for instance from a cerebral tumour. It may also occur in malignant hypertension and occasionally in the later stages of chronic nephritis. Headache and nausea may occur, with short episodes of visual loss. Treatment is of the underlying cause.

Editors' commentary

- 337** Highlights of the issue
G N Fuller, P E M Smith

Editorial

- 339** Withdrawal of tracheostomy ventilation in motor neurone disease: implementing advance directives
C J McDermott, C Faull

Reviews

- 341** Pure autonomic failure
T P Brown
- 349** Imaging in acute ischaemic stroke: pearls and pitfalls
J Caldwell, M K S Heran, B McGuinness, P A Barber
- 359** What a neurologist should know about depression in Parkinson's disease
M H M Timmer, M H C T van Beek, B R Bloem, R A J Esselink
- 369** Muscle hypertrophy and pseudohypertrophy
J Walters

A difficult case

- 380** Recurrent brain ischaemia and deep vein thrombosis: the clot thickens
D Turner, M Scully, S Stone, D J Werring
- 383** Withdrawal of invasive ventilation in a patient with motor neurone disease and total locked-in syndrome
A Gleeson, F Johnson
- 387** Eastern equine encephalitis
D Berlin, A I Gilani, A K Grewal, M Fowkes

Neurological rarities

- 392** Relapsing cerebral amyloid angiopathy-related inflammation: the wax and the wane
S Salam, M Anandarajah, S Al-Bachari, P Pal, J Sussman, H Hamdalla
- 396** Late-onset Tay-Sachs disease
A W Barritt, S J Anderson, P N Leigh, B H Ridha
- 400** Ictal pain in focal non-convulsive status epilepticus
S Casciato, A Morano, J Fattouch, M Fanella, M Albini, A T Giallonardo, C Di Bonaventura

Therapeutic intervention

- 403** Tracheostomy and salivary gland radiotherapy for severe sialorrhoea in motor neurone disease
A J Wills, J Colt, R Selby

Image of the moment

- 406** Collagen type VI-related myopathy
P V S de Souza, T Bortholin, J R S Pinheiro, F G M Naylor, W B V de Rezende Pinto, A S B Oliveira
- 408** Familial progressive bilateral facial paralysis in Finnish type hereditary amyloidosis
P V S de Souza, T Bortholin, F G M Naylor, R B Dias, W B V de Rezende Pinto, A S B Oliveira
- 410** Focal precentral gyrus involvement in osmotic demyelination
M R Turner, J Jacob, L Matthews, F Sheerin

Neurological letter from

- 412** Neurological letter from Kilimanjaro
M C J Dekker, S J Urasa, W P Howlett

Neuromythology

- 417** 'Organic' and 'non-organic': a tale of two turnips
J Stone, A Carson

Book club

- 419** *A portrait of the brain* by Adam Zeman
A Crawshaw, K Harding

Carphology

- 420** Carphology
A F Ben

ABN News

- 421** ABN News
J Lawrence, D J Nicholl

Letters to the editor

- 422** Pyramidal versus inverse pyramidal patterns in functional limb weakness
J Stone



This article has been chosen by the Editor to be of special interest or importance and is freely available online.



This article has been made freely available online under the BMJ Journals Open Access scheme. See <http://authors.bmj.com/open-access/>



This journal is a member of and subscribes to the principles of the Committee on Publication Ethics

www.publicationethics.org.uk



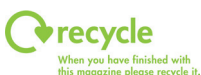

When you have finished with this magazine please recycle it.